

**PEDIATRIC UROLOGY CASE REPORTS**

ISSN 2148-2969

<http://www.pediatricurologycasereports.com> **Perineal and scrotal lymphangioma in a 3-year-old male patient: An unusual case report****Selma Erdogan Duzcu<sup>1</sup>, Hulya Ozturk<sup>2</sup>***Department of Pathology<sup>1</sup> and Pediatric Surgery<sup>2</sup>, Bolu Abant Izzet Baysal University, Medical School, Bolu, Turkey***ABSTRACT**

Lymphangioma is a rare cause of swelling in the perineal and scrotal regions. This case report describes the clinical, ultrasonographic, and histopathological findings of a 3-year-old pediatric patient with a diagnosis of perineal and scrotal lymphangioma.

**Key Words:** Lymphangioma; perineum; scrotum; child.

*Copyright © 2019 pediatricurologycasereports.com*

*Corresponding Author: Dr. Selma Erdogan Duzcu.*

*Department of Pathology, Bolu Abant Izzet Baysal University, Medical School, Bolu, Turkey.*

*E mail: [serdoganduzcu@hotmail.com](mailto:serdoganduzcu@hotmail.com)*

*ORCID ID: <https://orcid.org/0000-0001-6768-1275>*

*Received 2018-11-26, Accepted 2018-12-17*

*Publication Date 2019-01-01*

**Introduction**

Lymphangioma includes congenital benign lymphatic hamartomas located almost completely in the axillary and mediastinal regions (95%) [1,2]. The perineal and scrotal regions are very rare localizations [2,3]. Perineal lymphangioma, which is an extension of abdominal lymphangioma, is rarely isolated, as reported in a few cases in the literature [3,4]. Scrotal lymphangioma usually involves the scrotal walls, tunics, testes, epididymis, spermatic cord, and Colle fascia [5]. This case report describes the clinical, ultrasonographic, and histopathological findings of a 3-year-old pediatric patient with a diagnosis of perineal and scrotal lymphangioma.

**Case report**

A 3-year-old male patient was brought to the clinic by his parents, who had noticed a swelling in his perineal region that was present at birth and had gradually increased in size.



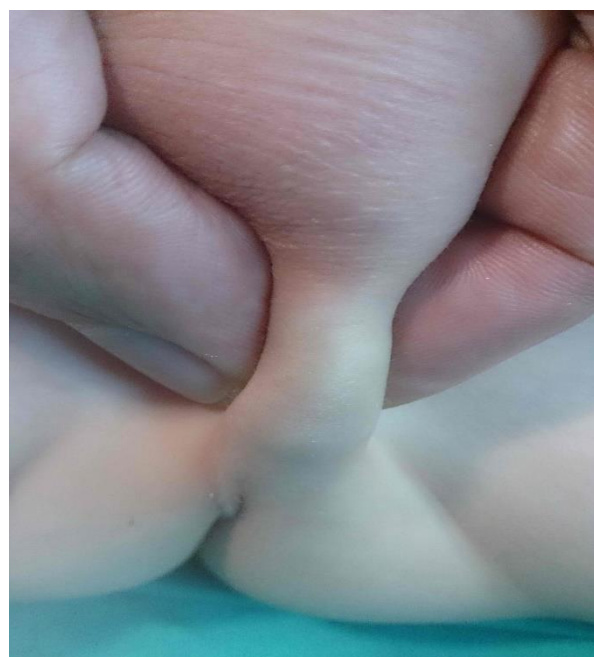

**Fig. 1.** The appearance of the perineal-scrotal mass in the examination.

His physical examination revealed a non-tender and medium-sized perineal mass  $2 \times 2$  cm in diameter (Fig. 1).

The left testis could be felt separately from the mass. The right scrotum was normal. Ultrasonography revealed a mass with microcystic areas in the perineal area. A diagnosis of lymphangioma was made based on the radiologic and clinical findings. An ultrasound of the abdomen was normal. The patient also had a hemangioma on the right eyelid and on the left elbow (Fig. 2. A, B).



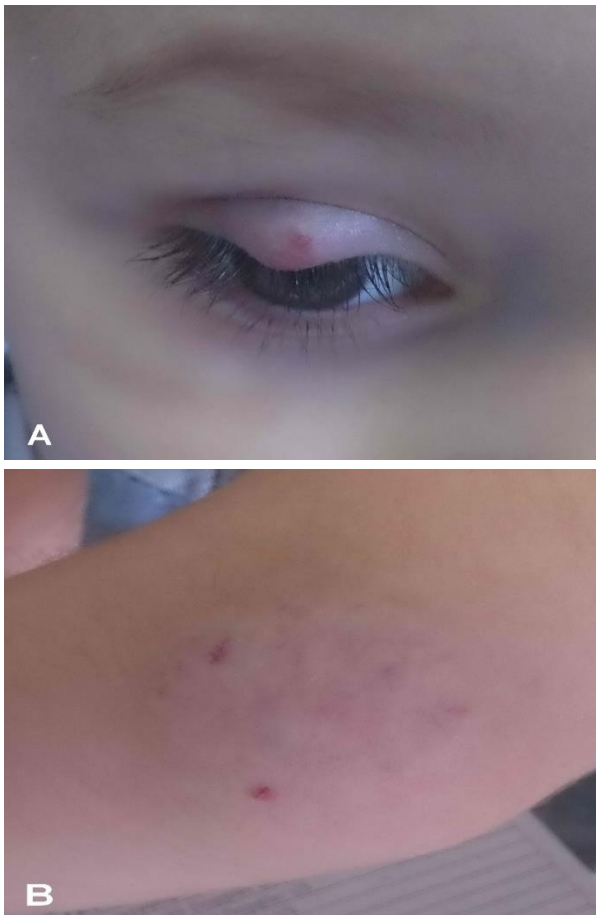

**Fig. 2. A, B.** The hemangioma on the right eyelid and left elbow.

The patient underwent exploratory surgery after routine examinations. A perineal and scrotal incision revealed a  $3 \times 3$  cm multilocular cystic mass that was adherent to the scrotal wall (Fig. 3). The left testis and the spermatic cord were healthy. The mass, along

with the overlying skin, was completely excised, and the wound was closed in layers over a negative suction drain, which was removed on the 2nd postoperative day. The postoperative period was uneventful, and the child was discharged in fair health on the 3rd postoperative day.



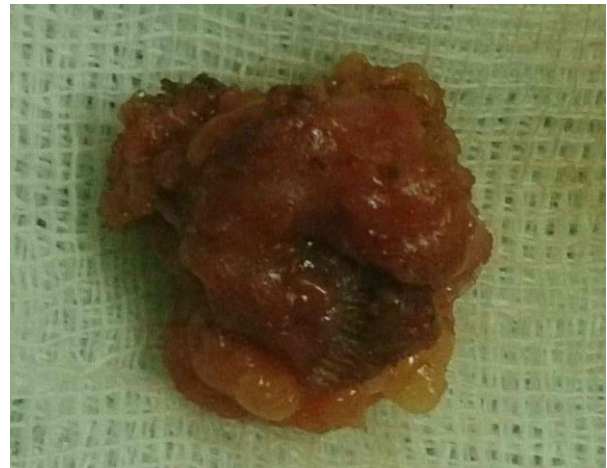

**Fig. 3.** The appearance of the excised cystic masses.

The cystic lesion was totally excised. Microscopically, dilated lymphatic channels, attenuated endothelial cells, lymphatic fluid and several lymphocytes within the lymphatic canal and smooth muscle fibers in the vessel walls were observed. The endothelial cells had no atypia or mitosis. Immunohistochemical staining revealed positive staining of the endothelial cells for CD31 and CD34. In addition, the tissue samples were stained weakly in the patchy style with vWf and negative with calretinin (Fig. 4. A-C). The histopathological investigation and immunohistochemical staining results were consistent with the preliminary diagnosis of cystic lymphangioma. During the 1-year follow-up, no problem was encountered.

### Discussion

Lymphangioma is a benign congenital malformation resulting from a communication

failure between the primitive lymphatics and venous channels, and it leads to the proliferation of lymphatic vessels and the formation of a cystic structure [1,6]. Histologically, lymphangiomas are divided into three subtypes: cystic, capillary, and cavernous.



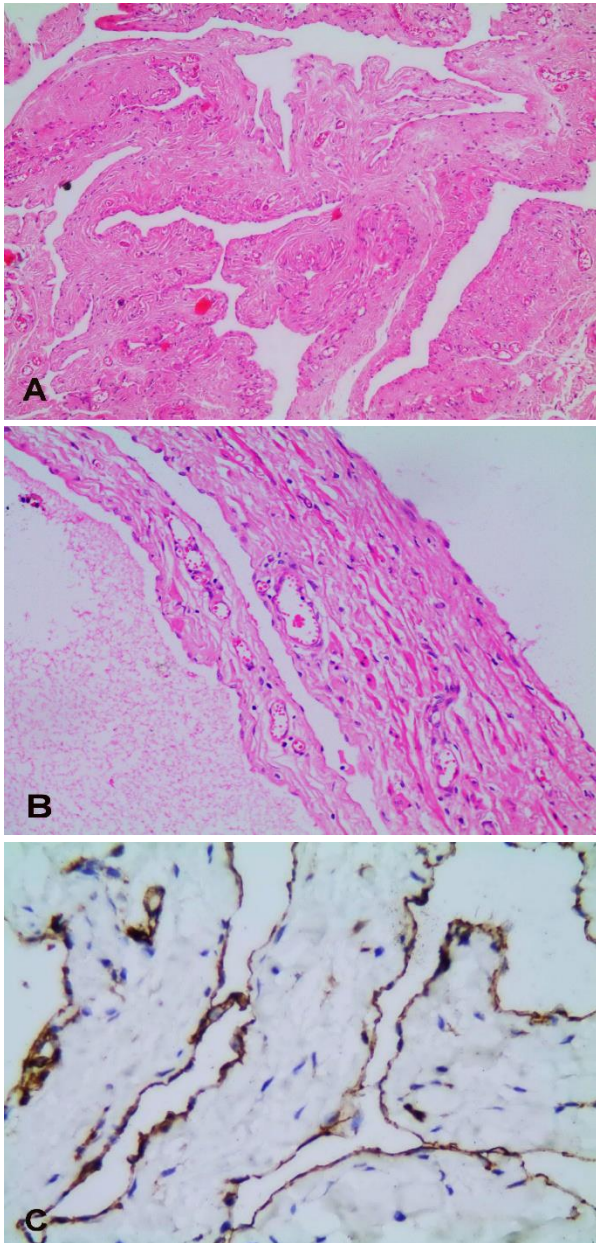

**Fig. 4.** A. Dilated lymphatic channels, lined by attenuated endothelial cells (H&E x400). B. Lymphatic fluid within the lymphatic canal and the presence of several lymphocytes (H&E x200). C. CD31 expression in the endothelial cells, x400.

The cystic type is the most common type of lymphangioma [7]. Lymphangioma localized in the perineal region is usually an extension of an abdominal lymphangioma. However, isolated perineal lymphangiomas have been reported in several cases in the literature [3].

The scrotum is a very rare site for lymphangioma [1,8,9]. Differential diagnoses of perineal lymphangioma include dermoid cyst, cystic hemangioma, lymphocele and mesothelial cyst [3,10]. Differential diagnoses of scrotal lymphangioma include hernia, hydrocele, varicocele, wide epididymal cyst, acute scrotal conditions and filariasis [2, 11,12]. Ultrasonography is an important diagnostic tool for the identifying cystic lymphangioma and shows a multicystic mass with internal septae [1,2,8].

Treatment of cystic lymphangioma involves the complete removal of the entire mass, together with the skin. Recurrence is infrequent, but incomplete excision may result in a relapse. An isolated perineal-scrotal lymphangioma has not been reported previously in the English literature. In our case, total excision of the mass was performed, and no recurrence developed during the long-term follow-up.

### Compliance with ethical statements

*Conflicts of Interest:* None.

*Financial disclosure:* None.

*Consent:* All photos were taken with parental consent.

### References

- [1]Singh S, Baboo ML, Pathak IC. Cystic lymphangioma in children: report of 32 cases including lesions at rare sites. *Surgery.* 1971;69(6):947-51.
- [2]Ratan SK, Ratan KN, Sehgal T, Maggu S. Spermatic cord lymphangioma in a 7-year-

- old child masquerading as a hydrocele. *BJU Int.* 2003;92 Suppl 3:e33.
- [3] Ergun T, Lakadamyali H. Isolated perineal lymphangioma: a unique perineal mass. *ANZ J Surg.* 2009;79(11):860.
- [4] York DG, Wolfe H, von Allmen D. Fetal abdomino-perineal lymphangioma: differential diagnosis and management. *Prenat Diagn.* 2006;26(8):692-95.
- [5] Koshy A, Tandon RK, Kapur BM, Rao KV, Joshi K. Retroperitoneal lymphangioma. A case report with review of the literature. *Am J Gastroenterol.* 1978;69(4):485-90.
- [6] Yokoigawa N, Okuno M, and Kwon AH. Cystic lymphangioma of the chest wall: A case report. *Case Reports in Gastroenterology.* 2014; 8(3): 393–97.
- [7] Lee WS, Kim YH, Chee HK, Lee SA, Kim JD, Kim DC. Cavernous lymphangioma arising in the chest wall 19 years after excision of a cystic hygroma. *Korean J Thorac Cardiovasc Surg.* 2011;44(5):380-82.
- [8] Loberant N, Chernihovski A, Goldfeld M, Sweed Y, Vais M, Tzilman B, et al. Role of Doppler sonography in the diagnosis of cystic lymphangioma of the scrotum. *J Clin Ultrasound.* 2002;30(6):384-87.
- [9] Kajal P, Nain Rattan K, S Malik V, Garsa V. Scrotal lymphangioma - a rare cause of scrotal swelling. *APSP J Case Rep.* 2013;4(1):5.
- [10] Yoo E, Kim MJ, Kim KW, Chung JJ, Kim SH, Choi JY. A case of mesenteric cystic lymphangioma: fat saturation and chemical shift MR imaging. *J Magn Reson Imaging.* 2006;23(1):77-80.
- [11] Parakh A, Dubey AP, Garg A, Khurana N, Aggarwal SK. Cystic lymphangiomatous hamartoma masquerading as massive ascites: *Indian J Pediatr.* 2009; 76(7):753-54.
- [12] Hurwitz RS, Shapiro E, Hulbert WC. Scrotal cystic lymphangioma: the misdiagnosed scrotal mass. *J Urol.* 1997; 158 (3 Pt 2):1182-85.

Access this article online

<http://pediatricurologycasereports.com>

Quick Response Code

